ANNALI ITALIANI DI CHIRURGIA

Digital Edition e-publish on-line ISSN 2239-253X

Direttore Nicola Picardi

Indocyanine Green (ICG) for the assessment of splenic perfusion during laparoscopic splenic artery aneurysmectomy.

A case report

Ann Ital Chir, 2021; 10 - Oct. 25 pii: S2239253X21036719 Online Epub

Andrea Bertolucci, Dario Tartaglia, Camilla Cremonini, Micheal Ginesini, Ismail Cengeli, Christian Galatioto, Federico Coccolini, Massimo Chiarugi.

Emergency Department Surgery e Trauma Center, New Santa Chiara Hospital, University of Pisa, Pisa, Italy

Indocyanine Green (ICG) for the assessment of splenic perfusion during laparoscopic splenic artery aneurysmectomy. A case report.

CASE REPORT: We describe the case of a 54-year-old man with a 20mm splenic aneurysm, who underwent laparoscopic aneurysmectomy, without splenic removal. The residual splenic blood supply was assessed by using indocyanine green i.v. administration.

CLINICAL FINDINGS: The patient presented at ED with abdominal pain, syncopal episode, and tachycardia. A CT scan with contrast showed hemoperitoneum with a 20mm splenic aneurysm, which was located at the bifurcation of the splenic and left gastroepiploic artery.

Treatment and Outcome Laparoscopic surgery was then warranted. Abdominal exploration revealed a serohemorrhagic collection without active source of bleeding. After opening the gastro-colic ligament and obtaining vascular control of the splenic artery, the aneurysm was clipped and resected. No macroscopic modifications occurred to the spleen. This finding was confirmed by intravenous administration of indocyanine green. The operating time was 265 minutes. During the postoperative course, a grade A pancreatic fistula occurred. The patient was discharged on postoperative day seventh. CLINICAL RELEVANCE: The management of true splenic artery aneurysms should be patient-tailored, considering the location of the aneurysm, operative risks and the patient's age, life expectancy and clinical status. The use of ICG in splenic surgery helps delineate the splenic parenchyma and evaluate residual splenic vascularization.

KEY WORDS: Indocyanine Green, Laparoscopy, Mini-invasive Surgery, Splenic Artery Aneurysm

Introduction

Splenic artery aneurysm (SAA) is the third most common abdominal aneurysm following aortic and iliac aneurysms. However, although these aneurysms represent the majority among splanchnic aneurysms, they are uncommon in the adult population ¹. Management of true SAAs is challenging, since most recommendations come from small cohort studies. Moreover, the diagnosis is often incidental due to their asymptomatic but potentially life-threatening nature. The etiology of splenic artery aneurysms remains unclear although SAAs seem to be associated with some conditions like collagen vascular disease, a-1-antitrypsin deficiency, hemodynamic and endocrine changes during/linked with pregnancy, and portal hypertension ¹.

SAAs should be treated when symptomatic or when bigger than 2 cm even if asymptomatic, moreover it is highly recommended to treat SAAs during pregnancy or in women of childbearing-age.

The current management strategies include conservative observation with radiographic surveillance; endovascular treatment such as transcatheter embolization or stenting; open or laparoscopic surgery consisting of aneurysm ligation or resection followed by eventual arterial reconstruction or splenectomy if necessary when the residual



Pervenuto in Redazione Giugno 2021. Accettto per la pubblicazione Luglio 2021

Correspondence to: Dario Tartaglia, MD, Emergency Department Surgery e Trauma Center, New Santa Chiara Hospital, University of Pisa, Via Paradisa, 2 56126 Pisa, Tuscany, Italy (e-mail: dario.tartaglia@unipi.it)

vascularization is insufficient ². This latter aspect still remains a challenge. Spleen preservation requires a sufficient residual blood supply to the spleen. Currently, there is no consensus about the quickest and safest method of blood supply evaluation.

Some authors propose the macroscopic evaluation of the organ after the aneurysmectomy, whereas others refer to intraoperative techniques like color Doppler ultrasonography or intraoperative fluorescence imaging. The appropriate indication for intervention and the operative technique for splenic artery aneurysms treatment remain controversial.

Case Description

A 54-year-old man was admitted to our Emergency Department for abdominal pain and syncopal episode. He had no episode of abdominal trauma, pancreatitis or portal hypertension. In his medical history, he had undergone right hemicolectomy for high grade dysplasia polyposis and subsequently, a robotic retromuscular hernia repair with bilateral transversus release (TARR) and polypropylene mesh for incisional hernia. At admission, tachycardia and pain on palpation at the periumbilical region without signs of peritonism were present. The patient underwent abdominal computed tomography that detected hemoperitoneum without a detectable active source, and a dimensional growth of a known splenic aneurysm (Fig. 1), which was better defined through vascular reconstruction (Fig. 2).

Due to the size (> 2 cm) and perihilar location (bifurcation in true splenic and left gastroepiploic artery) of the aneurysm, the presence of a hemoperitoneum, and a tendency to present hemodynamic instability, surgery was warranted. A laparoscopic approach was adopted (see video attached). The optic camera was introduced through the trocar inserted at the umbilicus; we used a 10 mm, 30° laparoscope. Two trocars were introduced at the right mid clavicular line and one at the left midclavicular line, for a total of three operative trocars. Abdominal exploration revealed a serohemorrhagic collection without active source of bleeding.

The exposure of the upper board of the pancreas was reached by opening the gastro-colic ligament. Vascular control was guaranteed by isolating and looping the proximal splenic artery. The aneurysm was clipped and resected with sharp dissection. The aspect of the spleen remained roughly unchanged after the aneurysmectomy. Furthermore, we administered intravenous indocyanine green that confirmed the validity of the residual perfusion of the spleen with the exception of a centimetric area at the lower pole (Fig. 3).

The operating time was 265 minutes. Histological examination showed loss of the muscular layer, arterial intimal hyperplasia with a small atherosclerotic plaque, and Monckeberg's calcific sclerosis of the tunica media. During the postoperative course, a grade A pancreatic fistula occurred. The patient was discharged seven days after surgery.

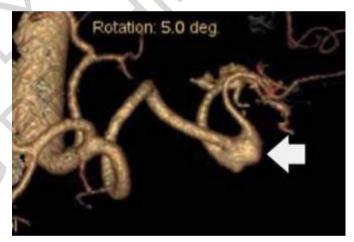



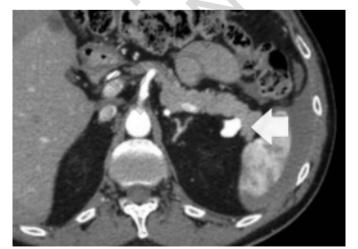



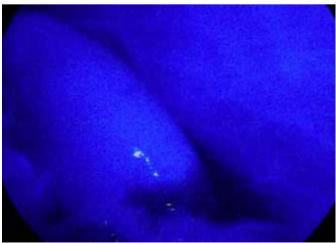

Fig. 3

Discussion

The management of true splenic artery aneurysms is challenging and must take into account patient's comorbidities and general performance status. Management strategies consist of a conservative approach, endovascular repair or surgical management. The clinical decision should be tailored on the basis of the location of the aneurysm, operative risks and the patient's age, life expectancy and clinical status. Endovascular treatment has better short-term results and lower post-procedure mortality, whereas surgery is associated with lower incidence of relapse and reintervention during follow-up ³. The laparoscopic procedure can be led using either a lateral or an anterior approach ^{4,5}. In the present case, we adopted an anterior approach in order to maintain good control over the whole abdomen. CT scan and vascular tridimensional reconstructions allowed us to plan the access to the aneurysm preoperatively. Splenic artery aneurysm can be treated with proximal and distal ligation but if the anatomic relationship with the pancreas makes it feasible, the aneurysm itself can be excised. We gained early control over the artery and this allowed us to dissect its entire course and finally proceed with the excision of the aneurysmal tract. While splenectomy may be required if the aneurysm is located at the hilus of the spleen ⁶, spleen preservation remains the goal in order to prevent future complications associated with splenectomy. Aiming to avoid splenectomy, some authors proposed an empirical criterion for evaluating the adequacy of splenic blood supply based on the color of the spleen after the aneurysmectomy 7. Other authors proposed an intraoperative color Doppler ultrasonography to check arterial flow signal inside the spleen before and after exclusion of the artery as essential to decide the appropriate procedure ⁸. More recently, intraoperative fluorescence imaging has been used to evaluate the residual splenic blood supply. In the present case, intravenous administration of indocyanine green was fundamental in order to check the splenic vascular supply after aneurysmatic resection. Indocyanine green (ICG) is usually used in the evaluation of residual vascularization during colorectal surgery, and flap perfusion during reconstructive surgery 9. The use of ICG in splenic surgery was recently described during a case of laparoscopic pseudocistectomy. This allowed a complete delineation of vital splenic parenchyma, allowing its preservation ¹⁰. In the present case, the use of indocyanine green allowed us to safely avoid splenectomy.

In conclusion, elective surgical treatment is indicated for the aneurysms exceeding 2 cm. Perihilar position and patient age reinforce the indication for surgical management. Spleen preservation remains the challenge and several existing techniques may help evaluating residual splenic blood supply after aneurysmectomy. None of these methods is definitely superior to the others, due to the rarity of the disease and the lack of large studies. The use of ICG in splenic surgery helps delineate the splenic parenchyma and evaluate residual splenic vascularization.

Riassunto

Un'adeguata gestione degli aneurismi dell'arteria splenica richiede una attenta valutazione della posizione dell'aneurisma, dei rischi operatori, dell' età e dello stato clinico del paziente. L'uso del verde di indocianina nella chirurgia splenica aiuta a valutare il parenchima splenico e la vascolarizzazione residua. Riportiamo il caso di un uomo di 54 anni giunto in pronto soccorso con dolore addominale, episodio sincopale e tachicardia. La TAC con mezzo di contrasto evidenziava emoperitoneo con un aneurisma splenico di 20 mm, localizzato in sede perilare. Vista la stabilità emodinamica, il paziente veniva sottoposto ad esplorazione laparoscopica, in cui si evidenziava una raccolta sieroemorragica senza segni di sanguinamento attivo. Dopo aver aperto il legamento gastro-colico e ottenuto il controllo vascolare dell'arteria splenica, l'aneurisma è stato resecato. Non sono state identificate modifiche macroscopiche alla milza. Tale reperto è stato confermato anche dalla somministrazione endovenosa di verde indocianina. Durante il decorso postoperatorio, è comparsa una fistola pancreatica di grado A, risoltasi con la sola terapia medica. Il paziente è stato quindi dimesso in settima giornata postoperatoria.

References

1. Corey MR, Ergul EA, Cambria RP, English SJ, Patel VI, Lancaster RT, Kwolek CJ, Conrad MF: *The natural history of splanchnic artery aneurysms and outcomes after operative intervention.* J Vasc Surg. 2016 Apr;63(4):949-57. doi: 10.1016/j.jvs.2015. 10.066. Epub 2016 Jan 11. PMID: 26792545.

2. Sulkowski L, Szura M, Pasternak A, Matyja M and Matyja A: *Pathogenesis, diagnosis and treatment of splenic artery aneurysms.* Austin J Vasc Med, 2016; 3(1): 1017.

3. Hogendoorn W, Lavida A, Hunink MG, Moll FL, Geroulakos G, Muhs BE, Sumpio BE: *Open repair, endovascular repair, and conservative management of true splenic artery aneurysms.* J Vasc Surg, 2014; 60(6):1667-76.e1. doi: 10.1016/j.jvs.2014.08.067. Epub 2014 Sep 26. PMID: 25264364.

4. de Csepel J, Quinn T, Gagner M: *Laparoscopic exclusion of a splenic artery aneurysm using a lateral approach permits preservation of the spleen.* Surg Laparosc Endosc Percutan Tech, 2001; 11(3):221-4. PMID: 11444759.

5. Lee SY, Florica O: *Laparoscopic resection of splenic artery aneurysm with preservation of splenic function.* Singapore Med J, 2008; 49(11):e303-4. PMID: 19037534.

6. Obuchi T, Sasaki A, Nakajima J, et al.: *Laparoscopic surgery for splenic artery aneurysm.* Surgical Laparoscopy, Endoscopy & Percutaneous Techniques. 2009 19 (4):338-340. DOI: 10.1097/sle. 0b013e3181a89206.

7. Iida A, Katayama K, Yamaguchi A: Laparoscopic resection for splenic artery aneurysm using the lateral approach: Report of two cases. Asian J Endosc Surg, 2013; 6(2):147-50. doi: 10.1111/ases.12000. PMID: 23602003.

8. Pietrabissa A, Ferrari M, Berchiolli R, Morelli L, Pugliese L, Ferrari V, Mosca F: *Laparoscopic treatment of splenic artery aneurysms*. J Vasc Surg, 2009; 50(2):275-9. doi: 10.1016/j.jvs.2009.03.015. PMID: 19631859.

9. Li K, Zhang Z, Nicoli F, D'Ambrosia C, Xi W, Lazzeri D, Feng S, Su W, Li H, Ciudad P, Tremp M, Zhang YX: *Application of indocyanine green in flap surgery: A systematic review.* J Reconstr Microsurg, 2018; 34(2):77-86. doi: 10.1055/s-0037-1606536. Epub 2017 Oct 9. PMID: 28992648.

10. Aggarwal RK, Mohanty BB, Prasad A: Laparoscopic splenic pseudocyst management using indocyanine green dye: An adjunct tool for better surgical outcome. Published online ahead of print, 2018 Nov 9. J Minim Access Surg, 2018; 15(2):154-57. doi:10.4103/jmas.JMAS_156_18