Giant aneurysm of the splenic artery in an elderly man Short report and review of the literature



Ann. Ital. Chir., 2005; 76: 275-279

Fabio Zampieri, Valerio Gentile, Piero Vincenzo Lippolis, Giuseppe Zocco, Massimo Chiarugi, Massimo Seccia

General and Emergency Surgery Unit, Department of Surgery, University of Pisa, Italy.

Giant aneurysm of the splenic artery in an elderly man. Short report and review of the literature

Splenic Artery Aneurysms (SAAs) are usually single and small lesions, and their size rarely exceed 3 cm. In a review of the literature from 1950 to date, only 18 aneurysms defined as "giant" were found in 15 reported papers. Case Report: A case of an 87-year-old man, successfully treated for a 7 cm wide aneurysm of the splenic artery is reported. Except for his age, the patient did not show any significant association with aneurysm-related diseases and was successfully submitted to en-bloc aneurysmectomy and splenectomy via open surgery.

KEY WORDS: Giant aneurysm, Splenic artery aneurysm, Visceral arteries aneurysm.

Introduction

The splenic artery is the third commonest site of intraabdominal aneurysms, which account for about 60% of all visceral arteries aneurysms ¹. Splenic Artery Aneurysms (SAAs) are usually single and small lesions, and their size rarely exceed 3 cm.; thus, aneurysms larger than 7-8 cm in size ("huge" or "giant aneurysms") must be considered extremely rare.

In the general population, on the basis of autopsy reports, the incidence of Splenic Artery Aneurysms (SAAs) ranges from 0.1 to 10%, with the highest rate in subjects over 60 ^{2,3}.

They are mainly found in women, particularly in those with a history of multiple pregnancies and in patients with portal hypertension, where they are observed in more than 10% of cases ^{2,4}.

With minor incidence, different associations are reported in the Literature ⁵⁻²⁸ (Table I).

Often asymptomatic, SAAs are detected incidentally during ultrasound or CT scan investigations or in emergency, due to a rupture. The risk of rupture increases

Pervenuto in Redazione Marzo 2005. Accettato per la pubblicazione Maggio 2005.

TABLE I – Review of less common related diseases

Author	T 044 F:1	37	
(Reference)	True SAAs - Etiology	Year	
Bechstein 5	Cystic Media Necrosis	1989	
Kamada ⁶	Hepatoma	1989	
Colovic R 7	Gaucher's Disease	1989	
Jimenez Lorente 8	Alpha 1 Antitrypsin Deficit	1989	
Isemer 9	Small Bowel Diverticulum	1990	
Froschle 10	Trauma	1991	
Seesko 11	Alpha 1 Antitrypsin Deficit	1991	
Seiler 12	Chronic pancreatitis	1993	
Dorval 13	Portal Aneurysm	1994	
Billeter 14	Inflammatory	1994	
Herman 15	Schistosomiasis	1994	
Sendra 16	Mesenteric Steal Syndrome	1995	
Dogan 17	Medial Degeneration	1995	
Yoshitomi 18	Cushing Disease	1996	
Dogan 19	Aortic Coarctation	1996	
Kala 20	Coagulopathy	1998	
Tandon 21	Post-Traumatic Pancreatitis	1999	
Corbi 22	Mycotic	1999	
Tazawa ²³	Lupus Erythematosus	1999	
Kanagasundaram 24	Kidney Polycystic Disease	1999	
Furukawa ²⁵	Pancreatic Carcinoma	2000	
Gaglio ²⁶	Alpha 1 Antitrypsin Deficit	2000	
Ebaugh ²⁷	Fibromuscular Dysplasia	2001	
Iki ²⁸	Chronic Pancreatitis	2003	

For correspondence: Massimo Seccia MD, ESVS, General and Emergency Surgery Unit, Dipartimento di Chirurgia, "Ospedale S. Chiara", Via Roma 57, 56100 Pisa, Italy, (E-mail: mseccia@dc.med.unipi.it).

proportionally to the aneurysm's size and involves mortality rates from 25 to 36% ²⁹⁻³¹.

We report a case of an 87-year-old man, successfully treated for a 7 cm wide aneurysm. Except for his age, the patient did not show any significant association with aneurysm-related diseases.

Pre-operative evaluation did not show important surgical risk factors and the patient was successfully submitted, via open surgery, to en-bloc aneurysmectomy and splenectomy.

Pre-operative and intra-operative findings and a review of the Literature are presented.

Case report

An 87-year-old male patient was referred to us by a medical unit for treatment of a "giant" asymptomatic SAA, which had been diagnosed five years before but was discharded "due to the patient's age".

A strategy of "wait and see" was then preferred until a recent abdominal echography revealed a significant increase of the aneurysm, which had passed from 4.5 to 7 cm in the last 18 months.

The most significant findings of the patient's medical history were a chronic myelodysplasia, a mild nephrotic syndrome, already treated with cortisone, and a multiple cholelithiasis.

Physical examination was negative for a well defined pulsatile mass and pre-operative cardiovascular and respiratory investigations (ABP, echocardiography and pulmonary function tests) did not show significant risk factors for surgery. Angiography (Fig. 1), Color Doppler US (Fig. 2) and

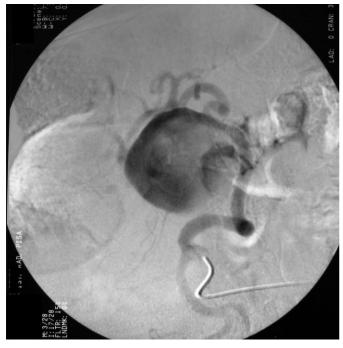

Fig. 1.

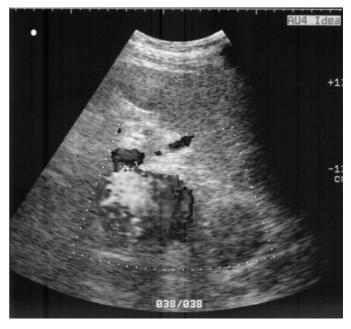

Fig. 2

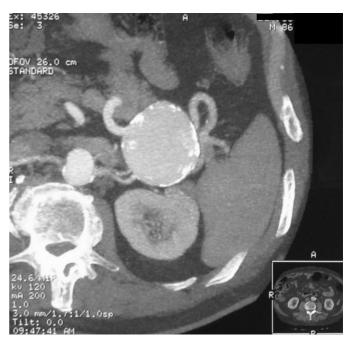

Fig. 3.

Angio-CT Scan (Fig. 3) revealed a large (6.5-7 cm.) saccular aneurysm in correspondence of the middle-distal third of the splenic artery. The aneurysmal lumen was free of thrombosis and its wall appeared thin, with a few scattered calcifications.

The visceral arteries and the aorta, as well as the splenic artery, proximal and distal to the aneurysm, did not show specific findings of a severe atherosclerotic disease. A moderate splenomegaly (14 cm x 10 cm.) was also observed. The patient was then operated on by a left subcostal

The patient was then operated on by a left subcostal access, extended to the right side in order to perform a simultaneous cholecystectomy.

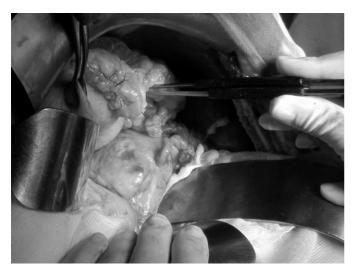

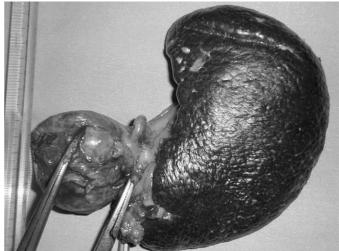

Fig. 4.

The inspection of the epiploic retrocavity demonstrated an intense fibrous reaction involving the proximal splenic artery and the aneurysm itself, while the distal splenic artery was substantially free from adhesions (Fig. 4). Once proximal arterial control was achieved, a medial reflection of the spleen and pancreas allowed a safe dissection of the aneurysm from the pancreatic tail, followed by an en-bloc splenectomy and aneurysmectomy (Fig.5). Surgery was completed by a retrograde cholecystectomy and closing up was carried out with a right sub-diaphragmatic drain.

Surgical outcome was uneventful and after a short survey in the ICU, the patient was discharged on the VII post-operative day.

Pathology showed that the aneurysmal wall was substituted

Fig. 5.

by a fibrous non-specific tissue, with few focal calcifications but without typical atherosclerotic lesions. The mild splenomegaly was consistent with a chronic congestive disease.

Discussion - Conclusion

The reported case presents many unusual aspects which mainly regard the size, the aethiology of the aneurysm and the patient's age.

In the unselected population, SAAs are uncommon as they are found in less than 0.2% of subjects. Their mean size is 2.1 cm. but aneurysms over 3 cm must be considered rare ³³.

Even though there is not an exact definition for "giant

TABLE II - "Giant" Splenic artery aneurysms: Review of the Literature

Size (cm)	Author (Reference)	Year	Cases	Sex	Age	Treatment/s
15	Palmer 34	1950	1	М	64	aneurysmectomy
15	Becker 35	1973	2	F	60	aneurysmectomy + splenectomy
18				M	74	fatal rupture
14	Glover 36	1982	1	F	27	arterial Îligature
30	Trastek 33	1982	1	*	*	*
30	Tam ³⁷	1988	1	M	64	aneurysmectomy + splenectomy
"giant"	Kamada ⁶	1989	1	M	49	embolization
> 8	Long 32	1993	2	M	78	ligature
> 5	Louvegny 38	1995	2	*	*	diagnostic description
12	Kehagias ³⁹	1998	1	F	37	aneurysmectomy + splenectomy
11	Bornet 40	1998	1	M	68	proximal ligature + endoaneurysmorraphy
7	Kaszynski 41	1999	1	M	54	aneurysmectomy +splenectomy
7	De Santis 42	2000	1	F	59	embolization
8	Pagliariccio 43	2003	1	M	55	aneurysmectomy + splenectomy
"giant" "giant"	Jeyamani 44	2003	1	M	40	embolization
4	Lupattelli 45	2003	1	M	56	embolization

^{*} data available from Medline Abstracts only.

aneurysms", we think that those larger than 5 cm. must be considered a separate entity, due to their exceptional occurrence and the related therapeutic problems.

In a review of the Literature from 1950 to date, only 18 aneurysms defined as "giant" were found in 15 reported papers ^{6, 32-45} (Table II) and the majority of them were treated surgically.

Minimally invasive procedures (such as percutaneous transcatether embolization) were preferred, mainly depending on high surgical risk, technical difficulties and/or severe associated diseases.

In our patient, in spite of the elderly age, an open surgical option was preferred, due to the acceptable risk and the aim of obtaining a complete ablation.

Intra-operative difficulties were mainly linked to the perianeurysmatic adhesions but a meticulous dissection of the proximal artery and a medial reflection of the splenopancreatic bloc made the resection easier and bloodless.

As far as the etiology of our reported case was concerned, the evidence of parietal calcifications and the elderly age were initially in favour of an arteriosclerotic pathogenesis.

Nevertheless, the absence of specific pathology findings and the surprisingly good morphology of the remaining arterial tree suggested that calcifications could be secondary rather than primary lesions, as already noted by others ².

The case we reported had an extremely favourable outcome, which demonstrated that too often the age factor by itself is wrongly considered discriminatory for a surgical option.

Riassunto

Gli aneurismi dell'arteria splenica (SAAs) sono di solito singoli e di piccole dimensioni non raggiungendo i 3 cm. Una revisione della letteratura apparsa dal 1950 al 2004, nei 15 articoli riportati, solo 18 aneurismi sono stati definiti come "giant".

Gli AA riportano il caso di un uomo di 87 anni trattato successivamente per un esteso aneurisma della vena splenica. Ad eccezione del dato relativo all'età del soggetto non è stata riscontrata alcuna relazione con altri aneurismi a questo correlati. Il paziente fu successivamente sottoposto ad un aneurismectomia en-bloc ed ad una splenectomia a cielo aperto.

References

- 1) Spittel JA, Fairbairn JF, Kincaid OW, ReMine WH: Aneurysms of the splenic artery. JAMA, 1961; 175:452-56.
- 2) Stanley JC, Fry WJ: Pathogenesis and clinical significance of splenic artery aneurysms. Surgery, 1974; 76(6):898-909.
- 3) Bedford PD, Lodge B: Aneurysm of the splenic artery. Gut, 1960;1:312-20.

- 4) Kobori L, van der Kolk MJ, de Jong KP, Peeters PM, Klompmaker IJ, Kok T, Haagsma EB, Slooff MJ: *Splenic artery aneurysms in liver transplant patients. Liver Transplant Group.* J Hepatol, 1997; 27(5):890-93.
- 5) Bechstein WO, Dralle H, Kemnitz J: Splenic artery aneurysm in cystic media necrosis (Erdheim- Gsell). Spleen-saving surgical therapy. Chirurg, 1989; 60(9):634-37.
- 6) Kamada K, Tarusawa N, Sasaki T, Tarusawa K, Kanehira Z, Takahasi S, Yodono H, Takekawa S: *A case report of hepatoma with a giant splenic aneurysm both treated by TAE therapy*. Rinsho Hoshasen, 1989; 34(8):957-60.
- 7) Colovic R: Splenic artery aneurysm in a patient with Gaucher's disease. Srp Arh Celok Lek, 1989; 117(1-2):107-13,
- 8) Jimenez Lorente AI, Sanchis L, Martinez Ibanez V, Margarit C, Allende E, Lloret J, Broto J, Boix-Ochoa J: *Alpha-1-antitrypsin deficiency associated with ruptured aneurysm of the splenic artery.* Chir Pediatr, 1989; 2(1):40-42.
- 9) Isemer FE, Bruggemann A, Ruschewski W, Peiper HJ: *Splenic artery aneurysm and diverticulum of the small intestine. A rare combination.* Chirurg, 1990; 61(1):68-70.
- 10) Froschle G, Meyer-Pannwitt U, Henne-Bruns D, Nicolas V: *Traumatically-induced aneurysm of the arteria lienalis.* Internist (Berl), 1991; 32(6):356-58.
- 11) Seesko HG, Ramaswamy A, Wagner PK: Ruptured aneurysm of the splenic artery in alpha 1- antitrypsin deficiency with liver cirrhosis and portal hypertension. Chirurg, 1991; 62(6):500-02. 1
- 12) Seiler C, Blumgart LH: Gastrointestinal hemorrhage due to splenic artery aneurysm pancreatic duct fistula in chronic pancreatitis. A case report and review of the literature. HPB Surg, 1993; 7(2):149-55.
- 13) Dorval ED, Yoshitomi S, Codjovi P, Amouyal G, Scotto B, Metmann EH, Fitoussi W, Luneau F: *Aneurysm of the portal vein associated with aneurysm of the splenic artery.* Gastroenterol Clin Biol, 1994; 18(5):520-24.
- 14) Billeter M, Franzeck UK, Von Segesser L, Schoepke W, Dammann-Scherrer C, Bollinger A: *Inflammatory aneurysm of the splenic artery*. Int Angiol, 1994; 13(2):160-63.
- 15) Herman P, Pugliese V, Chaib E, D'Albuquerque LA, Klajner S, Shu FB, Machado MC, Saad WA, Pinotti HW: *Splenic artery aneurysm in patients with hepato-splenic schistosomiasis mansoni and portal hypertension. Report of 3 cases.* Arq Gastroenterol, 1994; 31(4):149-53.
- 16) Sendra F, Safran DB, McGee G: A rare complication of splenic artery aneurysm. Mesenteric steal syndrome. Arch Surg, 1995; 130(6):669-72.
- 17) Dogan R, Demircin M, Pasaoglu I, Onat DA, Hamaloglu E, Kutluay L: Surgical treatment of splanchnic artery aneurysms secondary to medial degeneration: report of two cases. Thorac Cardiovasc Surg, 1995; 43(4):230-33.
- 18) Yoshitomi Y, Yoshimi H, Yutani C: A case of splenic artery aneurysm with Cushing's syndrome. Int J Cardiol, 1996; 54(3):263-65.
- 19) Dogan R, Demircin M, Hamaloglu E, Balkanci F, Gungen Y, Bozer AY: Coarctation of the abdominal aorta with left renal artery and splenic artery aneurysms. J Cardiovasc Surg (Torino), 1996; 37(5):457-61.
- 20) Kala Z, Hanke I, Slecthova M, Silhart Z, Dvorak V, Smajer

- B, Neumann C: Coagulopathy as an unusual manifestation of splenic artery aneurysm. Case report. Rozhl Chir, 1998; 77(2):66-68.
- 21) Tandon V, Shanna R, Pande GK: Post-traumatic pancreatitis with associated aneurysm of the splenic artery: report of 2 cases and review of the literature. Can J Surg, 19999; 42(3):215-19.
- 22) Corbi P, Manic H, Donal E, Roblot F, Rucher JP, Coisne D, Menu P: *Mycotic aneurysm of the splenic artery. A rare complication of surgically treated infectious endocarditis and its causative cardiac lesion.* Arch Mal Coeur Vaiss, 1999; 92(9):1221-224.
- 23) Tazawa, Shimoda M, Nagata T, Sasahara K, Bando T, Ansai Y, Shimizu T, Arai H, Sakamoto T, Fujimaki M, Tsukada K, Tazawa K: *Splenic artery aneurysm associated with systemic lupus erythematosus: report of a case.* Surg Today, 1999; 29(1):76-79.
- 24) Kanagasundaram NS, Perry EP, Turney JH: Aneurysm of the splenic artery in a patient with autosomal dominant polycystic kidney disease. Nephrol Dial Transplant, 1999: 14(1):183-84.
- 25) Furukawa H, Fukushima N, Shimada K: *Splenic artery aneury-sm secondary to pancreatic carcinoma*. Am J Gastroenterol, 2000; 95(12):3659-60.
- 26) Gaglio PJ, Regenstein F, Slakey D, Cheng S, Takiff H, Rinker R, Dick D, Thung SN: *Alpha-1 antitrypsin deficiency and splenic artery aneurysm rupture: an association?* Am J Gastroenterol, 2000; 95(6):1531-534.
- 27) Ebaugh JL, Chiou AC, Morasch MD, Pearce WH, Yao JS: Staged embolization and operative treatment of multiple visceral aneurysms in a patient with fibromuscular dysplasia: A case report. Vasc Surg, 2001; 35(2):145-48.
- 28) Iki K, Tsunoda T: Giant splenic artery aneurysm associated with chronic pancreatitis. Dig Surg, 2003; 20(1):10-11.
- 29) Adham M, Blanc P, Douek P, Henri L, Ducerf C, Baulieux J: *Laparoscopic resection of a proximal splenic artery aneurysm.* Surg Endosc, 2000; 14(4):372.
- 30) Mattar SG, Lumsden AB: The management of splenic artery aneurysms: experience with 23 cases. Am J Surg, 1995; 169(6):580-84.
- 31) Carr SC, Mahvi DM, Hoch JR, Archer CW, Turnipseed WD: Visceral artery aneurysm rupture. J Vasc Surg, 2001; 33(4): 806-11.
- 32) Long CD, Bakshi KR, Kahn MB, Roberts AB: Giant splenic artery aneurysm. Ann Vasc Surg, 1993; 7(5):474-78.

- 33) Trastek VF, Pairolero PC, Joyce JW. Hollier LH, Bernatz PE: *Splenic artery aneurysms.* Surgery, 1982; 91(6):694-99.
- 34) Palmer TH: Aneurysms of the splenic artery. N Engl J Med, 1950; 21; 243(25):989-93.
- 35) Becker JA, Twersky J, Kinkhabwala.: Giant aneurysm of the splenic artery. Br J Radiol, 1973; 46(546):419-23.
- 36) Glover SG, Smith CC, Engeset J, Koruth NM: *Unusual presentation of giant splenic artery aneurysm*. Br J Surg, 1982; 69(5):247.
- 37) Tam TN, Lai KH, Tsai YT, Lee SD, Lay CS, Ng WW, Lo GH, Lin HJ, Lee FY, Yu TJ, et al.: *Huge splenic artery aneurysm after portocaval shunt.* J Clin Gastroenterol, 1988; 10(5):565-68.
- 38) Louvegny S, Coulier B, Puttemans T, Joris JP, Mailleux P, Mairy Y: 2 cases of giant aneurysm of the splenic artery: contribution of Doppler echography. J Belge Radiol, 1995; 78(3):177-79.
- 39) Kehagias MT, Tzalonikos MT, Moulopoulos LA, Gouliamos AD, Mourikis DA, Vlahos LJ: *MRI of a giant splenic artery aneury-sm.* Br J Radiol, 1998; 71(844):444-46.
- 40) Bornet P, Medjoubi SA, Tissot A, Jurado A, Hibon J, Terris C: Giant aneurysm of the splenic artery-a case report. Angiology, 2000; 51(4):343-37.
- 41) Kaszynski M, Hasiura R: Splenic artery aneurysm case report. Med Sci monit, 1999:5(6):1213-215.
- 42) De Santis M, Ariosi P Ferretti A, Casolo A. Manenti A, Romagnoli R: *Embolization of giant aneurysm and pseudoaneurysm of the splenic artery*. Eur Radiol, 2000; 10(6):1032.
- 43) Pagliariccio G, Carbonari L, Angelini A, Faragona S, Alo FP: Giant aneurysm of the splenic artery: case report and review of the literature. Ann Ital Chir, 2003; 203-7.
- 44) Jeyamani R, Shyamkumar NK, Narayanan K, Subhash HS, George B, Kurian G: Giant splenic artery mycotic aneurysm presenting with massive hematemesis. Indian J Gastroenterol, 2003; (4):147-48
- 45) Lupattelli T, Garaci FG, Sandhu C, Tisone G, Simonetti G: Endovascular treatment of giant splenic aneurysm that developed after liver transplantation. Transpl Int, 2003; 16(10):756-60.